

ABA: 2193

S0

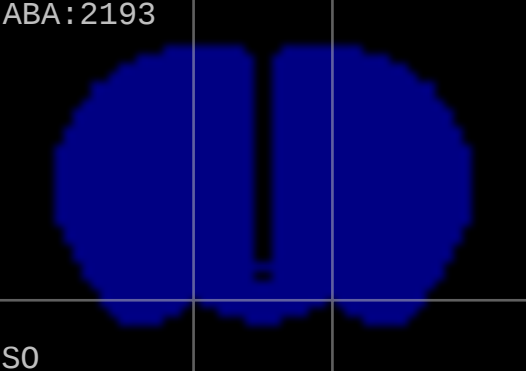

A blue brain scan image, likely an axial slice, showing a symmetrical pattern of high intensity (blue) against a black background. A vertical line runs through the center of the image, and a horizontal line runs across the middle, intersecting at the center. The image is labeled 'ABA: 2193' in the top left corner and 'S0' in the bottom left corner.