ABA:67767451

DM

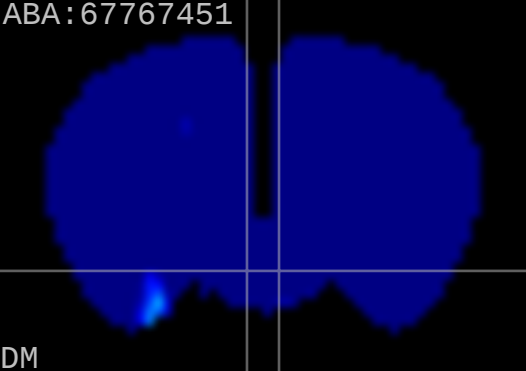

A coronal brain scan image, likely a PET or SPECT scan, showing a cross-section of the brain. The image is predominantly blue, indicating low activity, with a small, bright blue/yellow region in the lower-left quadrant, suggesting a focal area of increased activity. The image is divided into four quadrants by a vertical and a horizontal white line. The text 'ABA:67767451' is in the top-left corner, and 'DM' is in the bottom-left corner.