ABA: 68191492

S0

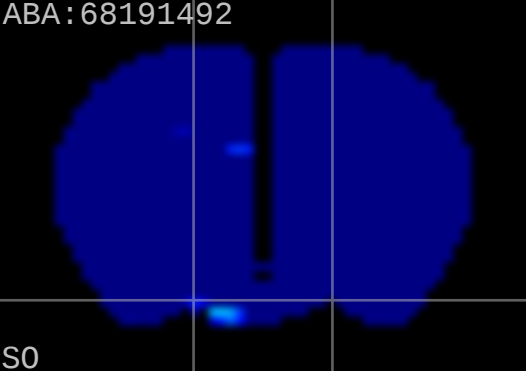

A blue brain scan image, possibly an MRI or PET scan, showing a cross-section of a brain. The image is predominantly blue with some lighter blue areas indicating higher intensity or activity. A vertical line runs down the center of the image, and a horizontal line runs across the middle. The intersection of these lines is at the bottom center of the image.