ABA:68300851

VMH



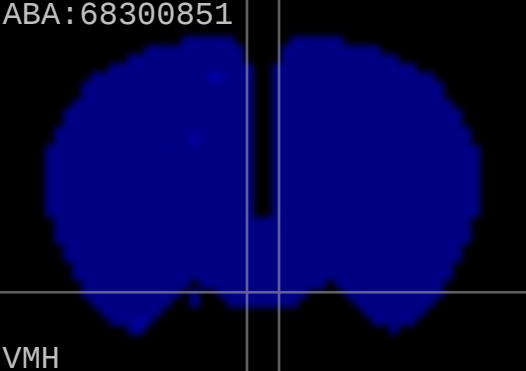

The image shows a coronal section of a brain. A large, irregularly shaped region in the medial prefrontal cortex is highlighted in a solid blue color. This region is roughly symmetrical across the midline but slightly larger on the left side of the image. The rest of the brain tissue is shown in grayscale. A vertical white line runs down the center of the brain, and a horizontal white line runs across the middle, intersecting at the center of the blue region. The text 'ABA:68300851' is in the top left corner, and 'VMH' is in the bottom left corner.