ABA: 68341758

ventral S

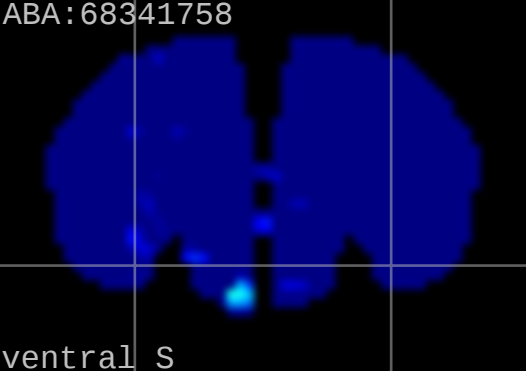

A coronal brain scan image, likely from a PET or SPECT study, showing a blue highlighted region in the ventral striatum. The image is overlaid with a white grid. The text "ABA: 68341758" is in the top left, and "ventral S" is in the bottom left.