ABA: 68443441

Arc

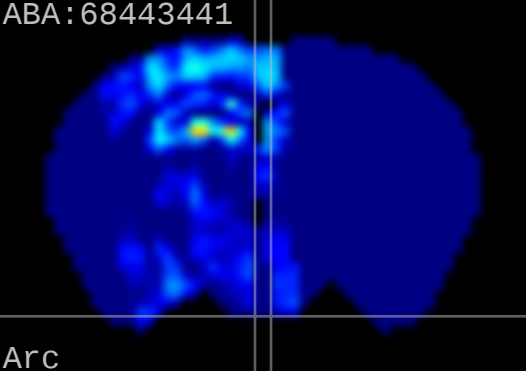

A coronal brain scan image, likely a PET or SPECT scan, showing a localized area of high intensity (yellow/red) in the left hemisphere, indicating a potential lesion or abnormality. The image is overlaid with a grid.