ABA: 68563068

Pn



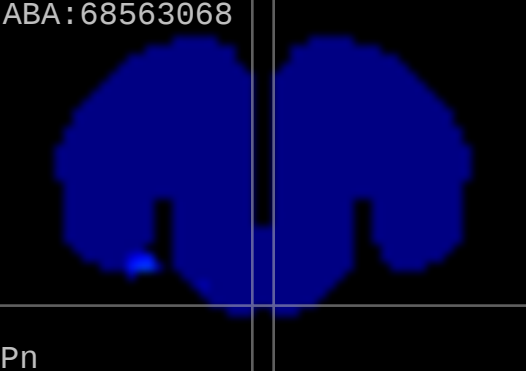

The image displays a 2x2 grid of brain scans, likely axial slices. The top-left scan shows a small, localized blue activation in the lower-left region of the brain. The other three scans (top-right, bottom-left, and bottom-right) show no significant activation, appearing as uniform dark blue. A white crosshair is centered on the grid, dividing it into four equal quadrants.