ABA: 68637808

Cb lobe

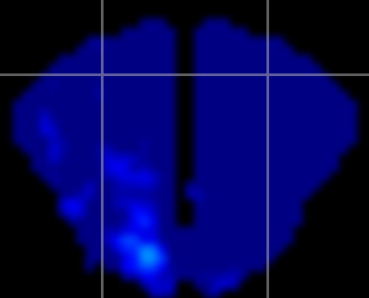

A brain scan image, likely an axial slice, showing a blue highlighted region in the cerebellar lobe. The image is overlaid with a white grid. The text 'ABA: 68637808' is in the top left, and 'Cb lobe' is in the bottom left.