ABA: 68666822

Pn



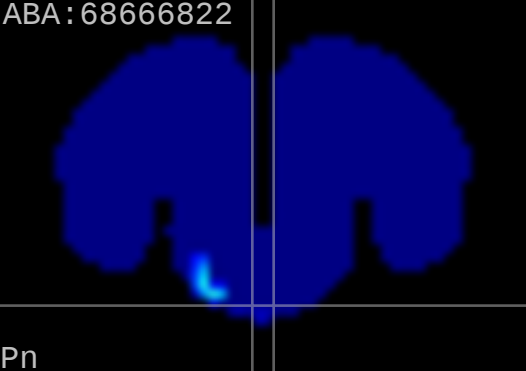

The image displays a brain scan, likely an MRI, with a cross-section showing two hemispheres. A vertical line divides the image into two halves. The left hemisphere (viewer's left) shows a blue highlighted region in the lower-left quadrant, which appears to be a small, curved structure. The right hemisphere (viewer's right) is mostly uniform in color. The background is black.