ABA: 68667192

Cb lobe

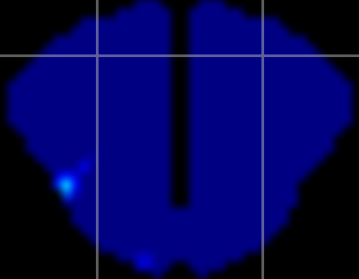

A brain scan image, likely an axial slice, showing a blue highlighted region in the cerebellar lobe. The image is overlaid with a white grid. The text 'ABA: 68667192' is in the top left, and 'Cb lobe' is in the bottom left. The blue region is located in the lower-left quadrant of the image, with a few smaller blue spots nearby.