ABA: 6866772

Cb lobe

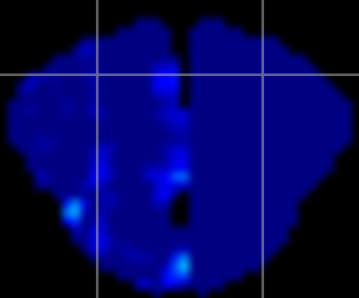

A brain scan image, possibly a PET or SPECT scan, showing a cross-section of a brain. A central region is highlighted in blue, indicating areas of increased metabolic activity or tracer uptake. The image is overlaid with a white grid consisting of three vertical and three horizontal lines, dividing the image into a 4x4 grid of squares. The blue region is roughly circular and centered, with some internal structure visible. The background is black.