ABA:68744182

VMH



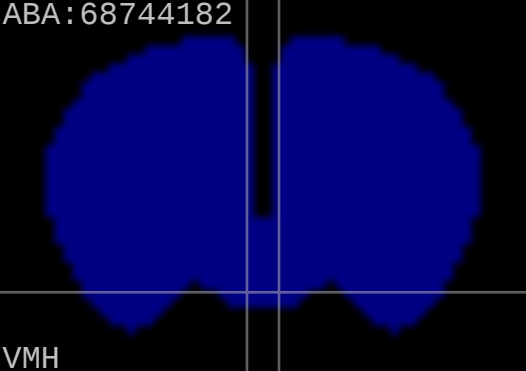

The image shows a coronal section of a brain. A large, irregularly shaped region in the medial prefrontal cortex is highlighted in a solid blue color. This region is roughly symmetrical about the midline and extends laterally and anteriorly. A vertical white line represents the midline, and a horizontal white line is positioned below the brain slice. The text 'ABA:68744182' is in the top left, and 'VMH' is in the bottom left.