ABA: 68744564

Cb lobe



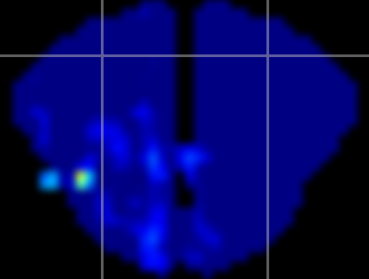

A brain scan image, likely an fMRI or PET scan, showing a cross-section of the brain. The image is predominantly blue, indicating low activity. A small, bright yellow-green cluster is visible on the left side, indicating a region of high metabolic or functional activity. The image is overlaid with a white grid. The text 'ABA: 68744564' is in the top left, and 'Cb lobe' is in the bottom left.