ABA: 68744863

MD

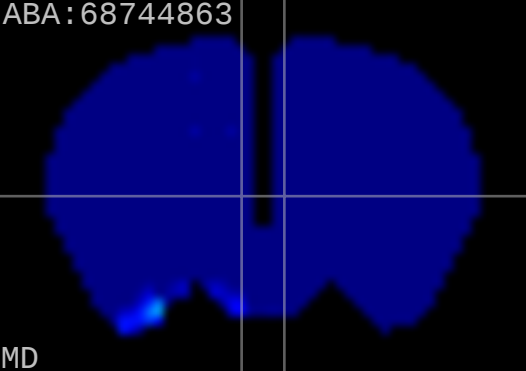

A brain scan image, likely an MRI, showing a cross-section of a brain. The image is predominantly black, with a large, irregularly shaped blue region in the center, representing a specific area of interest. A white crosshair is overlaid on the image, dividing it into four quadrants. The blue region is located in the lower-left quadrant, with a small, brighter blue spot near the bottom edge. The text 'ABA: 68744863' is visible in the top-left corner, and 'MD' is visible in the bottom-left corner.