ABA: 68745582

Pn



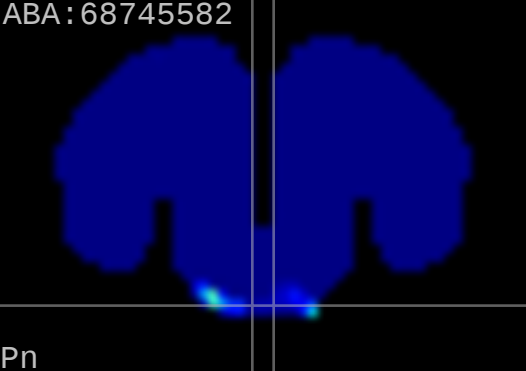

The image displays a brain scan, likely a PET or SPECT scan, showing two hemispheres. The scan is predominantly blue, indicating low activity. There are some lighter blue and green areas at the bottom, possibly indicating higher activity or a different region. The text 'ABA: 68745582' is in the top left and 'Pn' is in the bottom left.