ABA: 68745588

A posterior

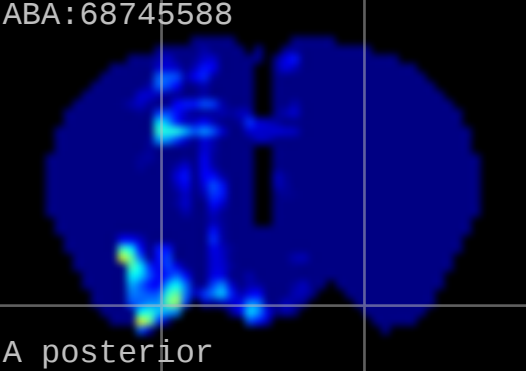

A brain scan image, likely a PET or SPECT scan, showing a cross-section of the brain. The image is predominantly blue, with some areas of higher intensity (yellow and green) visible, particularly in the lower-left quadrant. The image is overlaid with a white grid consisting of a vertical line and a horizontal line, dividing the brain into four quadrants. The text 'ABA: 68745588' is located in the top-left corner, and 'A posterior' is located in the bottom-left corner.