ABA:68797691

A anterior

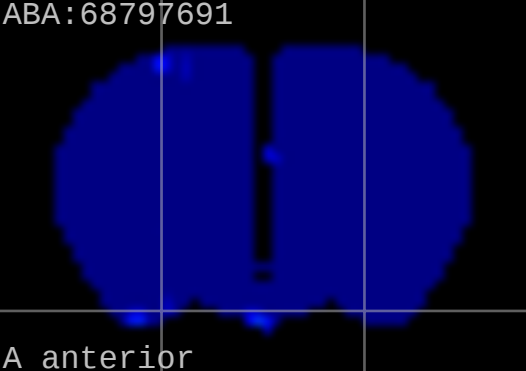

A blue brain scan image, likely a PET or SPECT scan, showing a cross-section of a brain. The image is predominantly blue with some lighter blue areas indicating higher activity. A vertical white line and a horizontal white line intersect at the center of the brain. The text 'ABA:68797691' is located at the top left, and 'A anterior' is at the bottom left.