ABA: 68798603

Cb lobe

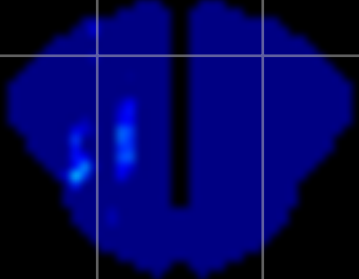

A brain scan image, likely an axial slice, showing a blue highlighted region in the cerebellar lobe. The image is overlaid with a white crosshair. The text 'ABA: 68798603' is in the top left and 'Cb lobe' is in the bottom left.