ABA: 68918733

Cb lobe



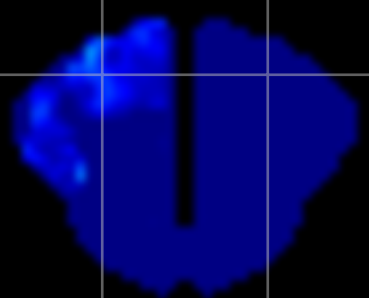

The image displays a blue-colored brain scan, likely an axial slice. A prominent vertical structure is visible in the center, possibly representing the corpus callosum or a similar midline structure. To the left of this central structure, there is a distinct, somewhat elongated lobe, which is labeled 'Cb lobe' in the bottom left corner. The entire scan is set against a black background and is overlaid with a white grid consisting of two vertical and one horizontal line.