ABA: 68924467

VMH

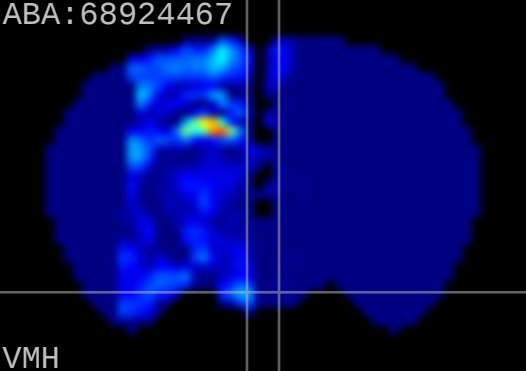

A coronal brain scan image, likely a PET or SPECT scan, showing a localized area of high activity (yellow/red) in the left hemisphere. The image is divided into four quadrants by a vertical and horizontal white line. The label ABA: 68924467 is in the top-left corner, and VMH is in the bottom-left corner.