ABA: 69015482

Cb lobe



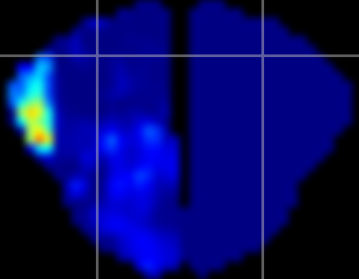

The image displays a coronal cross-section of a human brain. A prominent, vertically elongated region of high metabolic activity is visible in the left cerebellar hemisphere, indicated by a color gradient from blue to yellow and red. The rest of the brain tissue shows lower activity levels, represented by blue and black tones. A white crosshair is overlaid on the image, with the vertical line passing through the center of the brain and the horizontal line intersecting the area of high activity.