ABA: 69028318

CPu medial



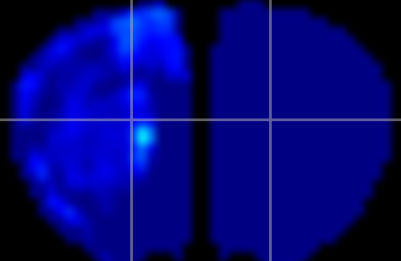

The image displays a medial view of a brain scan. A blue highlighted region is visible in the left hemisphere, centered around the midline. The brain is divided into four quadrants by a vertical and a horizontal white line. The blue region is primarily located in the upper-left and lower-left quadrants, with a small, brighter spot near the center of the brain.