ABA: 69028677

VMH



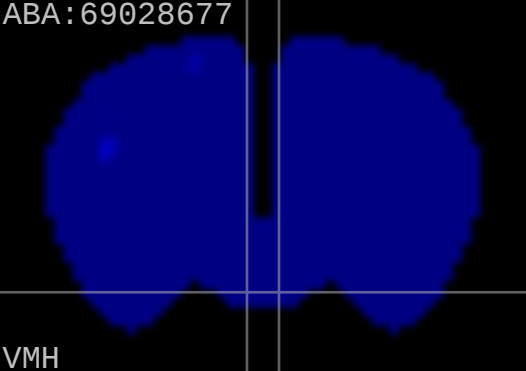

The image shows a coronal section of a brain. A large, irregularly shaped region in the center is highlighted in a solid blue color. This region is roughly symmetrical about the midline but has some internal asymmetry. The surrounding brain tissue is shown in grayscale. A vertical white line runs down the center of the image, and a horizontal white line runs across the middle, intersecting at the center of the blue region. The text 'ABA: 69028677' is in the top left, and 'VMH' is in the bottom left.