ABA: 69080708

Cb lobe

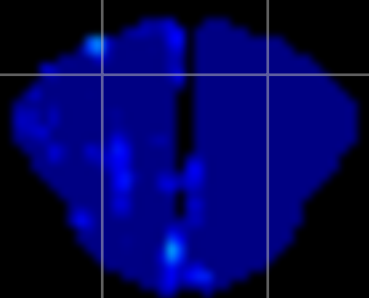

A brain scan image, likely a PET or SPECT scan, showing a cross-section of the brain. A specific region in the cerebellar lobe is highlighted in blue, indicating areas of increased metabolic activity or blood flow. The image is overlaid with a white grid. The text 'ABA: 69080708' is located in the top left corner, and 'Cb lobe' is in the bottom left corner.