ABA: 69170300

SCN

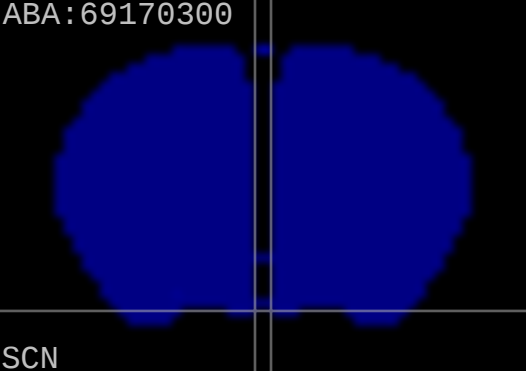

A coronal section of a brain, likely from a rodent, showing two large, symmetrical blue regions. These regions are located in the lateral areas of the brain, possibly representing the suprachiasmatic nucleus (SCN) or similar structures. The brain is centered on a vertical axis, and the blue regions are separated by a narrow midline. The background is black, and the blue regions have a slightly irregular, textured appearance.