ABA: 69236646

IC

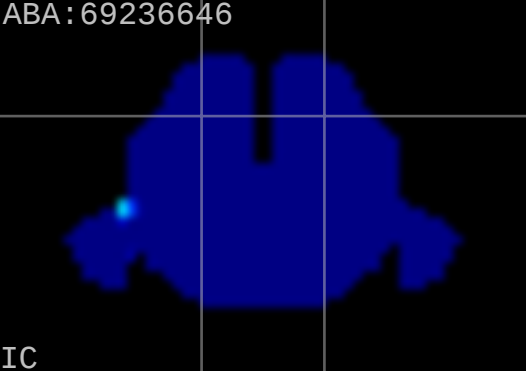

The image displays a brain scan, likely a PET or SPECT scan, with a blue highlighted region. A small, bright cyan spot is visible within the blue region on the left side of the image. The image is overlaid with a white crosshair.