ABA: 69237221

VMH



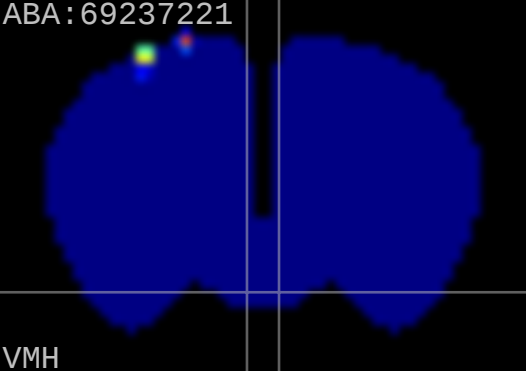

The image displays a coronal cross-section of a brain. A large, irregularly shaped region is highlighted in a solid blue color, covering most of the brain's cross-section. In the upper-left quadrant of this blue region, there is a small, distinct spot of high intensity, appearing as a mix of yellow and red. The rest of the brain area is black. A white vertical line and a white horizontal line intersect at the center of the image, forming a crosshair.