ABA: 69257618

VA/VL

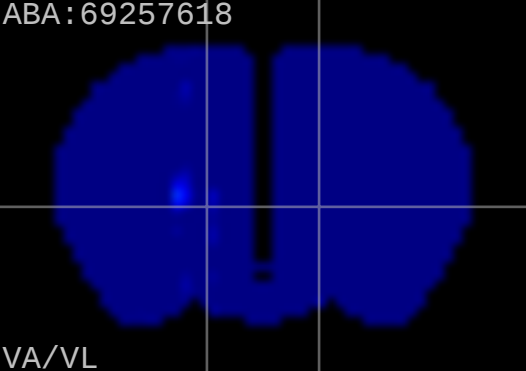

A coronal brain scan image, possibly a PET or SPECT scan, showing a cross-section of the brain. The image is predominantly blue, with a white grid overlaid. A small, bright blue spot is visible in the left hemisphere, near the center. The text 'ABA: 69257618' is in the top left, and 'VA/VL' is in the bottom left.