ABA: 69262116

A anterior

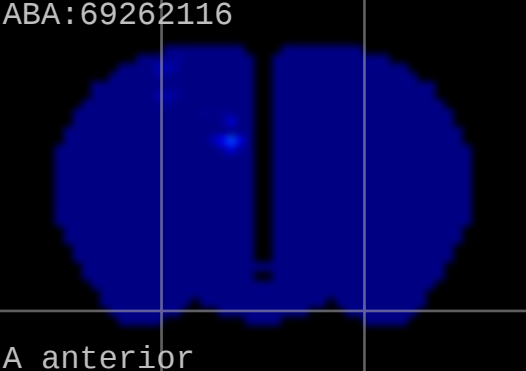

A blue brain scan image, likely a PET or SPECT scan, showing a cross-section of the brain. The image is predominantly blue with some lighter blue areas indicating higher activity. A vertical white line and a horizontal white line intersect at the center of the brain. The text 'ABA: 69262116' is located in the top left corner, and 'A anterior' is located in the bottom left corner.