ABA: 69288650

VPM/VPL



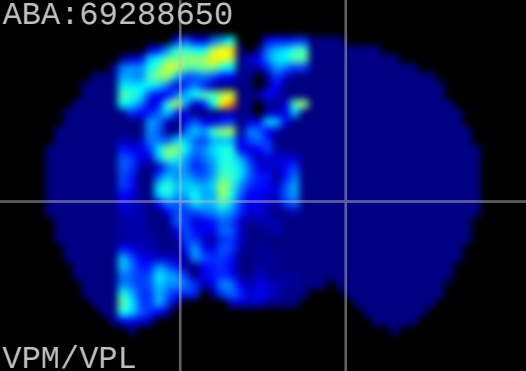

A brain scan image, likely an fMRI or PET scan, showing a cross-section of the brain. The image is divided into four quadrants by a white crosshair. The left half of the image shows a bright, yellowish-orange region, indicating high signal intensity or activation. The right half is dark blue, indicating low signal intensity. The text 'ABA: 69288650' is in the top left, and 'VPM/VPL' is in the bottom left.