ABA: 69289677

IC

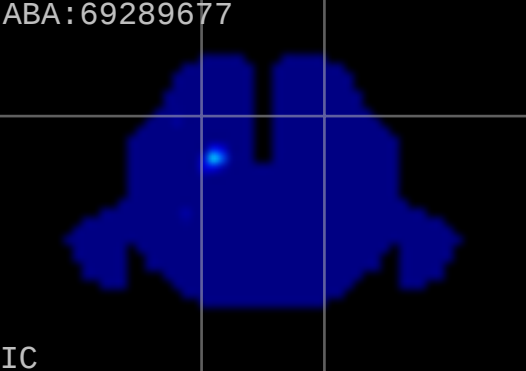

The image displays a brain scan, likely a PET or SPECT scan, with a blue highlighted region indicating areas of increased metabolic or functional activity. The brain is shown in a coronal or axial cross-section. A white crosshair is centered on the image, with the intersection point located within the blue highlighted area. The text 'ABA: 69289677' is positioned in the top left corner, and 'IC' is in the bottom left corner.