ABA: 69290585

IC

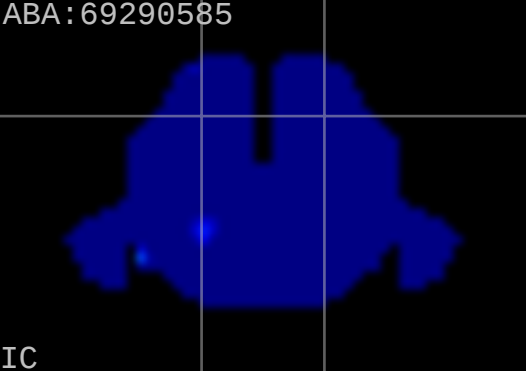

A coronal brain scan image, likely a PET or SPECT scan, showing a blue highlighted region in the left hemisphere. The image is overlaid with a white crosshair. The text 'ABA: 69290585' is in the top left and 'IC' is in the bottom left.