ABA: 69671845

A posterior

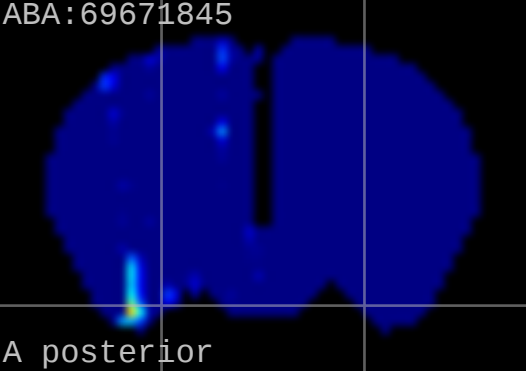

A brain scan image, likely a PET or SPECT scan, showing a cross-section of the brain. The image is predominantly blue, indicating low activity. A small, bright yellow/red area is visible in the lower-left quadrant, indicating a localized area of high activity. The image is overlaid with a white crosshair.