ABA: 69735024

Cb lobe



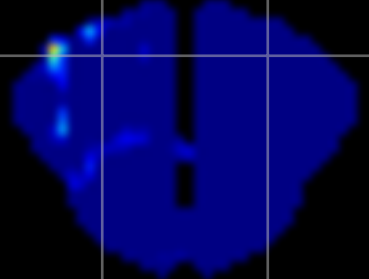

A brain scan image, likely a PET or SPECT scan, showing a cross-section of the brain. The image is predominantly blue, indicating low activity, with a small, bright yellow and orange cluster of activation in the left hemisphere, labeled 'Cb lobe'. The image is overlaid with a white grid.