ABA: 69752155

VPM/VPL

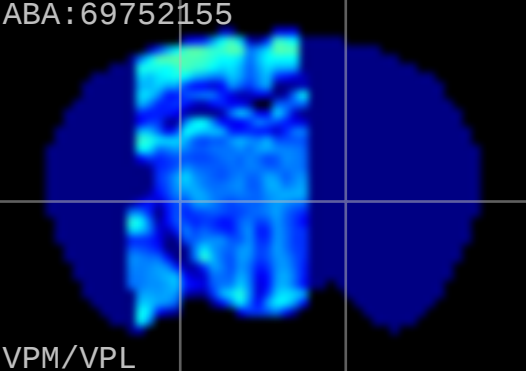

A brain scan image, likely an fMRI or PET scan, showing a cross-section of the brain. The image is predominantly blue, with a central region of higher intensity (yellow and red) indicating activation. The activation is localized to the VPM/VPL region, which is the primary somatosensory cortex. The image is overlaid with a white grid.