ABA: 69782485

MG



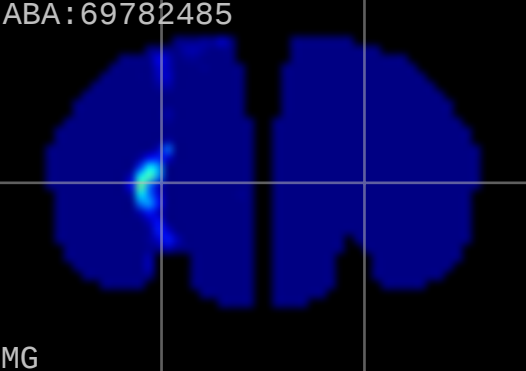

The image displays a coronal cross-section of a human brain. A prominent, localized area of high-intensity signal, appearing as a bright yellow-green spot, is situated in the left hemisphere, specifically within the region of the middle gyrus. The rest of the brain tissue is represented by a uniform blue color. A white crosshair is overlaid on the image, with its vertical line passing through the center of the focal area and its horizontal line intersecting it.