ABA: 69817841

VMH



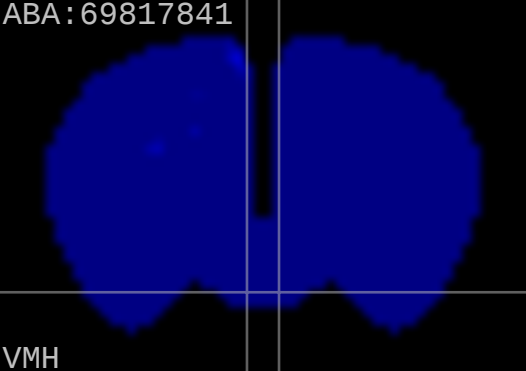

The image shows a coronal section of a brain. A specific region in the medial prefrontal cortex is highlighted in blue. The brain is oriented with the anterior side at the top. A vertical line and a horizontal line intersect at the center of the brain slice.