ABA: 69837872

ME



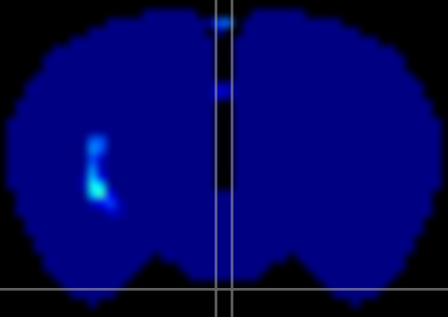

This is a coronal PET scan of a human brain. The image shows a cross-section of the brain with a color scale where blue represents low metabolic activity and yellow/red represents high metabolic activity. A prominent, bright yellow/red focal area is visible in the left hemisphere, indicating a region of increased glucose metabolism. The rest of the brain shows relatively uniform, lower-level blue activity. A vertical white line is drawn down the center of the image, and a horizontal white line is drawn across the middle, intersecting at the center of the brain.