ABA: 69838649

S0

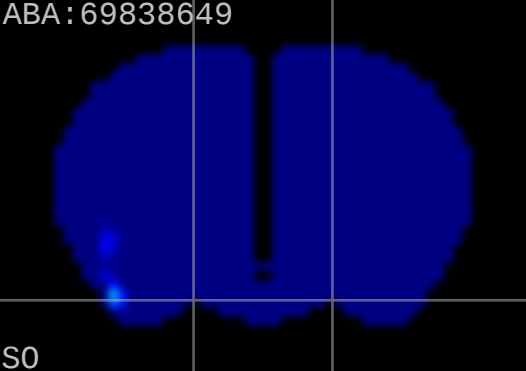

A blue brain scan image, possibly an MRI or PET scan, showing a cross-section of a brain. The image is predominantly blue with some lighter blue areas indicating higher intensity or activity. A vertical line and a horizontal line intersect in the center of the image, dividing it into four quadrants. The text 'ABA: 69838649' is located in the top left corner, and 'S0' is in the bottom left corner.