ABA:70203615

VPM/VPL



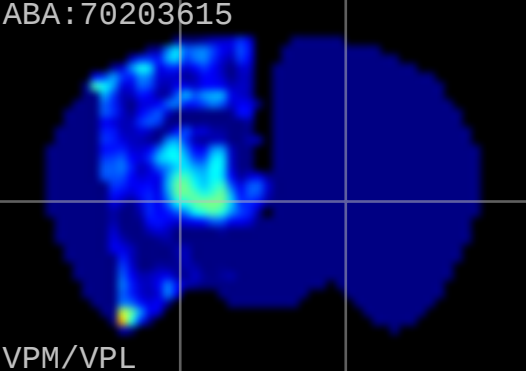

This is a brain scan image, likely a PET or SPECT scan, showing a localized area of high activity (yellow/red) in the VPM/VPL region. The rest of the brain shows low activity (blue). The image is divided into four quadrants by a vertical and a horizontal line. The text 'ABA:70203615' is in the top left, and 'VPM/VPL' is in the bottom left.