ABA:70231224

VMH



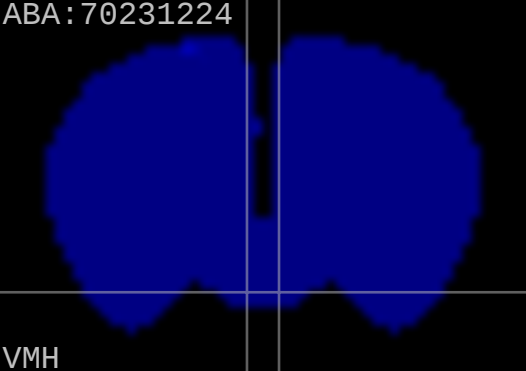

The image shows a coronal section of a rodent brain. A large, irregularly shaped area in the medial prefrontal cortex is highlighted in a solid blue color. This area is roughly symmetrical across the midline but slightly larger on the left side of the image. The rest of the brain tissue is shown in grayscale. A vertical white line runs through the center of the brain, and a horizontal white line runs across the middle, intersecting at the center of the blue area. The text 'ABA:70231224' is in the top left corner, and 'VMH' is in the bottom left corner.