ABA:70231242

SPa ventral



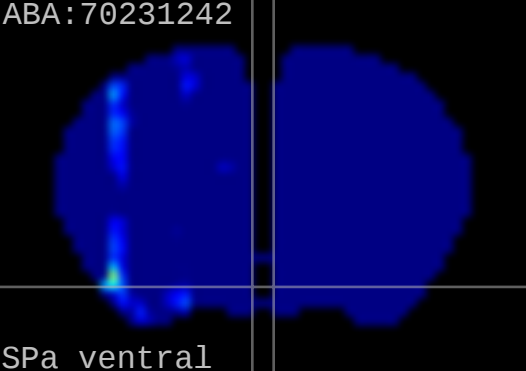

The image displays two side-by-side brain scan slices, likely from a PET or SPECT study, showing SPa ventral activity. The left slice shows a prominent vertical band of high activity (yellow and red) in the posterior region, while the right slice shows a more uniform, lower-level activity pattern. Both slices are overlaid with a white crosshair grid.