ABA: 70429345

Cb lobe

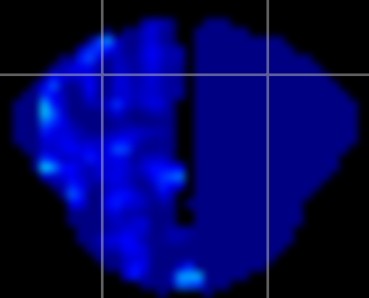

A brain scan image, likely an MRI or PET scan, showing a cross-section of the brain. A specific region, identified as the 'Cb lobe' (cerebellar lobe), is highlighted in a bright blue color. The image is overlaid with a white grid. The text 'ABA: 70429345' is located in the top left corner, and 'Cb lobe' is in the bottom left corner.