ABA:70445568

LH

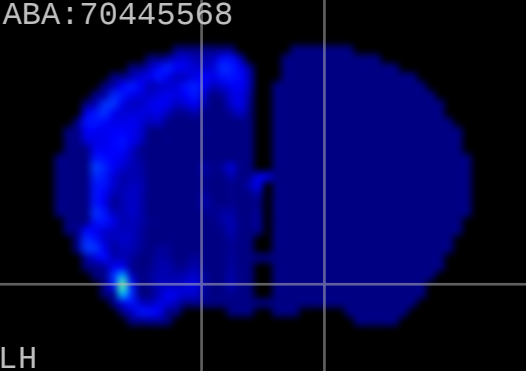

A coronal brain scan image, likely a PET or SPECT scan, showing a blue highlighted region in the left hemisphere. The image is overlaid with a white grid. The text 'ABA:70445568' is in the top left, and 'LH' is in the bottom left.