ABA: 70445676

VPM/VPL



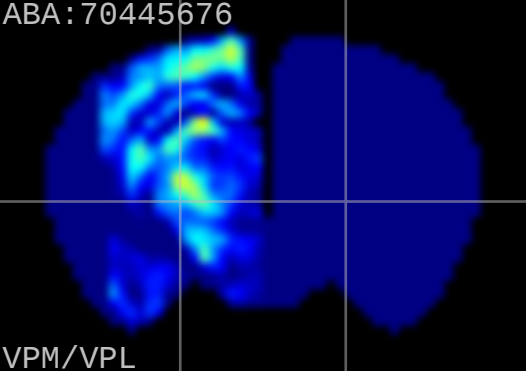

A brain scan image, likely an fMRI or PET scan, showing a cross-section of the brain. The image is divided into four quadrants by a white crosshair. The left hemisphere (viewer's left) shows a cluster of bright yellow and orange pixels, indicating areas of high metabolic activity or blood flow. The right hemisphere (viewer's right) is predominantly dark blue, indicating low activity. The text 'ABA: 70445676' is in the top left, and 'VPM/VPL' is in the bottom left.