ABA:70539129

VMH

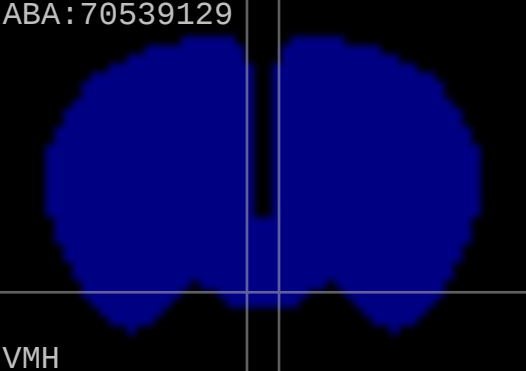

A coronal brain slice is shown with a blue highlighted region in the ventral medial hypothalamus (VMH). The brain is centered, with the midline visible. The blue region is located in the lower central part of the brain, symmetrically on both sides of the midline. The text 'ABA:70539129' is in the top left, and 'VMH' is in the bottom left.