ABA:70539202

SC

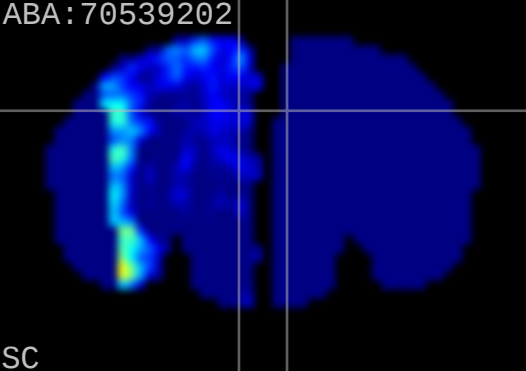

A coronal brain scan image, likely a PET or SPECT scan, showing a bright, vertical, curved structure on the left side, which appears to be the spine or a specific anatomical feature. The image is labeled 'ABA:70539202' at the top and 'SC' at the bottom left. The rest of the brain area is mostly dark blue, indicating low activity or a baseline scan.