ABA:70539202

ventral S

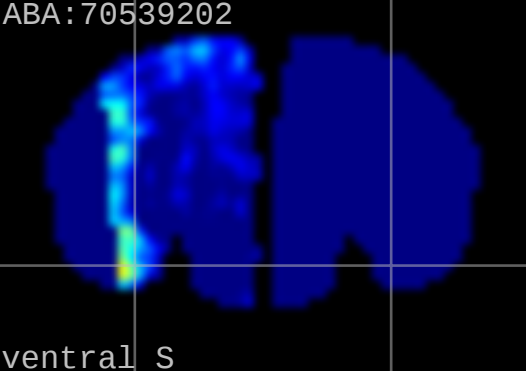

A brain scan image, likely a PET or SPECT scan, showing a cross-section of the brain. The image is predominantly blue, indicating low activity. A vertical strip of high activity, colored yellow and red, is visible on the left side of the image. The image is labeled 'ABA:70539202' at the top and 'ventral S' at the bottom.