ABA: 70785744

Cb lobe

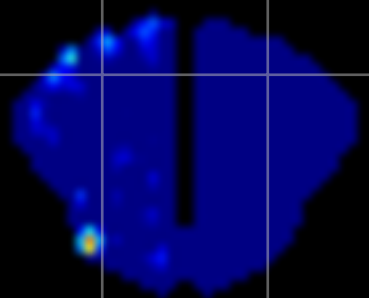

A brain scan image, possibly a PET or SPECT scan, showing a cross-section of a brain. The image is predominantly blue, with a central vertical black line. A white grid is overlaid on the image. The text 'ABA: 70785744' is in the top left, and 'Cb lobe' is in the bottom left. There are some bright spots, particularly one near the bottom left corner.