ABA: 70919549

VMH



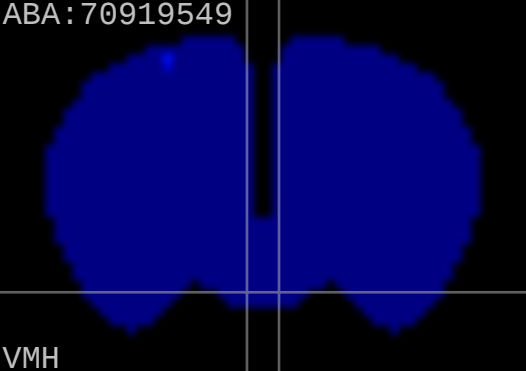

The image shows a coronal section of a brain. A red, irregularly shaped area is highlighted in the upper left quadrant, representing the ventral medial hypothalamus (VMH). The rest of the brain slice is shown in grayscale. A white crosshair is centered on the brain slice.